# **Head & Face Medicine**



Review Open Access

# Cutaneous lesions of the external ear

Michael Sand\*<sup>1</sup>, Daniel Sand<sup>2</sup>, Dominik Brors<sup>3</sup>, Peter Altmeyer<sup>4</sup>, Benno Mann<sup>1</sup> and Falk G Bechara<sup>4</sup>

Address: <sup>1</sup>Department of General and Visceral Surgery, Augusta Kranken Anstalt, Academic Teaching Hospital of the Ruhr-University Bochum, Germany, <sup>2</sup>Department of Physiological Science, University of California Los Angeles (UCLA), Los Angeles, California, USA, <sup>3</sup>Department of Otorhinolaryngology, Head and Neck Surgery, Ruhr-University Bochum, Germany and <sup>4</sup>Department of Dermatology and Allergology, Ruhr-University Bochum, Germany

 $Email: Michael Sand *-michael.sand @ ruhr-uni-bochum.de; Daniel Sand --ucla\_daniel @ yahoo.com; Dominik Brors --dominik.brors @ rub.de; Peter Altmeyer --p.altmeyer @ derma.de; Benno Mann --mann @ augusta-bochum.de; Falk G Bechara --f.bechara @ elis-stiftung.de$ 

Received: 27 September 2007 Accepted: 8 February 2008

\* Corresponding author

Published: 8 February 2008

Head & Face Medicine 2008, 4:2 doi:10.1186/1746-160X-4-2

This article is available from: http://www.head-face-med.com/content/4/1/2

© 2008 Sand et al; licensee BioMed Central Ltd.

This article is available if offi. http://www.fiead-face-filed.com/contend-f/

This is an Open Access article distributed under the terms of the Creative Commons Attribution License (http://creativecommons.org/licenses/by/2.0), which permits unrestricted use, distribution, and reproduction in any medium, provided the original work is properly cited.

#### **Abstract**

Skin diseases on the external aspect of the ear are seen in a variety of medical disciplines. Dermatologists, othorhinolaryngologists, general practitioners, general and plastic surgeons are regularly consulted regarding cutaneous lesions on the ear.

This article will focus on those diseases wherefore surgery or laser therapy is considered as a possible treatment option or which are potentially subject to surgical evaluation.

# **Anatomical characteristics**

When evaluating skin lesions on the ear, specific anatomical peculiarities should be considered. The outer ear consists of the skin bearing external ear canal and the auricle. Both are of elastic cartilage covered with skin. It is attached to the periost and poorly vascularised. The epidermis on the concave aspect lies on a very thin subcutis which is strongly attached to the auricular cartilage. In contrast the convex aspect of the outer ear has a thicker subcutis with a stronger layer of subcutaneous fat which causes a certain laxity and displaceability compared to the concave side. An additional anatomical uniqueness is the high concentration of holocrine ceruminal glands in the skin of the external ear canal. The cerumen may mask existing diseases of the skin in the entrance of the external ear canal. In case of a ceruminal obstruction, an adequate assessment of the external auditory meatus should be done only after cleaning, which may demask existing dermatosis. The auricle is susceptible to environmental influences and trauma. Because of its exposed localization, the ear is particularly liable to the effects of ultraviolet (UV) light and, consequently, to pre-neoplastic and neoplastic skin lesions. Further, it has a sound-transmitting function and is located at a visible, esthetically obvious site, drawing considerable attention from the patient. Depending on the localization, lesions on the external ear which lead the patient to seek professional help are noticed by the patient himself or by a relative or friend.

When hidden areas of the outer ear are affected, consultation may be delayed until very late in the disease process. This is especially true for malignant tumors which may often present at an invasive stage, due to the minimal thickness of the skin compared to other parts of the body. In many cases, optimal medical care for patients with skin diseases of the external ear requires an interdisciplinary approach dermatological, ear-nose-throat and surgical collaboration. Below, the most important and frequent skin diseases of the ear which are potentially subject to surgical or laser therapy are described. Because of the large

number of different diagnosis a description of all pathologic conditions of the external ear seems to be impossible. Hence, we limited our description to the diseases which are frequent or call for special attention because of their prognosis.

# Epithelial tumors of the external ear Non-malignant tumors

Seborrhoic keratosis (Syn.: seborrhoic wart, senile wart, and basal cell papilloma)

Seborrhoic keratosis is one of the most common nonmalignant tumor of the external ear. It appears as a light brown, mostly flat, sometimes exophytic papular lesion which originates from proliferative epithelial cells (Fig. 1). Its spread increases with age and can potentially affect the whole ear, including the external auditory canal [1]. Ultraviolet light exposure, human papillomavirus infection, hereditary factors, action of oestrogen and other sex hormones are among those factors which have been suggested in the aetiology of this disease [2]. Secondary malignant changes may occur but are extremely rare [3]. Although treatment varies from pure trichloroacetic acid, cryotherapy to electrodessication, we prefer simple curettage or excisional surgery. Since it may be confused with malignant melanoma or squamous cell carcinoma, obtaining a specimen for histology is essential. Histologically this lesion can be devided into seven subtypes: acanthotic; hyperkeratotic; adenoidal or reticulated; clonal; irritated; inverted follicular keratosis; and melanoacanthoma variants [3]. Especially irritated types of seborrhoic keratosis can be misdiagnosed as squamous cell carcinoma as they frequently show active cellular appearances and a downward proliferation of the active epithelial cells. Therefore a sufficient amount of biopsy should be sent for

Figure I Seborrhoic keratosis. Brownish, exophytic tumor with a velvety to finely verrucous surface. Location on the retroauricular site with partial spreading on the helical rim.

histologic evaluation in cases of macroscopically suspicious lesions which cannot be clearly evaluated as a common seborrhoic keratosis.

Atheroma (Syn.: sebaceous cyst, atheroma, steatoma, keratinous cyst)

Atheroma is a benign tumor which is mostly located at the back of the earlobe. On clinical exam, it appears as a 5 – 25 mm firm, displaceable nodule and may show signs of secondary infection. Sometimes, a pinpoint depression at the surface of the cyst corresponds to the infundibulum of a pre-existing hair follicle. The high density of sebaceous glands over the earlobe predisposes the ear for this lesion. Therapy consists of spindle-shaped excision to prevent recurrence. Other techniques of removal include punch biopsy aspiration followed by curettage and avulsion of the cyst wall. Cysts removed from the back of the ears have the highest recurrence rates (13% and 13.8%) [4]. Regardless of the chosen treatment, thorough removal of the cyst wall seems therefore to be essential for reducing the high recurrence rates.

Granuloma fissuratum (Syn.: acanthoma fissuratum)

Granuloma fissuratum is a reactive process of the skin usually caused by chronic trauma from ill-fitting eyeglass frames. The constant pressure of an ill-fitting frame leads nearly always to an unilateral, skin colored to light red, tender mass of granulation tissue behind the auricle with an exophytic, elliptic growth pattern and a central notch (Fig. 2). Its macroscopic appearance has been compared to that of a coffee-bean. It should be kept in mind for resembling malignant tumors. It is a benign differential diagnosis of basal cell carcinoma or squamos-cell carcinoma which can often be managed readily with a correc-

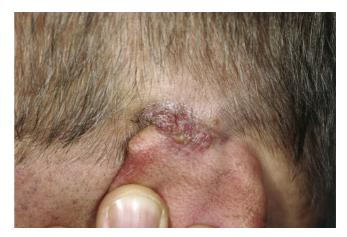

Figure 2
Ganuloma Fissuratum. Skin colored to light red, tender mass of granulation tissue behind the auricle with an exophytic, elliptic growth pattern and a central notch.

tion of the ill-fitting eyeglass frame [5-7]. A few cases are reported in the literature, the exact epidemiologic data is not available as many patients never seek professional help about it.

#### Pre-neoplasia

Actinic keratoses (Syn.: solar keratoses or senile keratoses)

Actinic keratoses is a UV light-induced lesion which is often located on the ear, especially on the helical rim. Its frequency increases with age and can progress to invasive squamous cell carcinoma in 20%, a malignant transformation which treatment can prevent [8]. Its prevalence is higher in individuals with fair complexion. Mostly, a welldefined patch with a rough texture, 3-8 mm in diameter, and typical erythematous base is visible, accompanied by occasional hyperkeratosis. However the lesion may grow to large hyperkeratotic plaques with several centimeters in diameter. Signs of inflammation may occur. In the case of a persistent, recurrent, or isolated lesion, a biopsy is recommended to confirm the diagnosis [9]. Effective treatment options are curettage, photodynamic therapy, laser therapy, topical 5-floururacil (5-FU), diclofenac, colchicine, imiquimod and retinoid application [10-13].

#### Cutaneous Horn (Syn.: cornu cutaneum)

Cutaneous Horn is not a pathological diagnosis. A variety of primary underlying processes, benign, premalignant or malignant, can cause this lesion [14-17]. It presents a mostly asymptomatic, variably sized, keratotic mass arising from the superficial layers of the skin or deeply from the cutis [18]. It generally occurs on sites, which are subjected to actinic radiation, with the upper part of the face and the ears being the most common area [19]. In a case series of 643 cutaneous horns, 40% were derived from malignant or premalignant epidermal lesions (squamos cell carcinoma, actinic keratosis), and 60% from benign lesions [17]. The important issue when dealing with this lesion is accurate determination of the nature of the processes at its base. An underlying lesion with malignant or premalignant potential at the base of a cutaneous horn is a common finding wherefore we recommend excision and histology.

# Malignant tumors

Basal cell carcinoma (Syn,: basalioma, basal cell epitelioma)
Basal cell carcinoma (BCC) accounts for 90% of all malignant cutaneous lesions in the head and neck region and is therefore the most common type of skin cancer on the ear. It makes up one fifth of neoplasms that involve the ear and the temporal bone [20]. The vast majority of BCC occurs on the auricular helix and periauricular area which are especially susceptible as they are exposed to the most UV light. Nevertheless 15% arise in the external auditory canal. Five different clinical forms are distinguished in the literature: nodular-ulcerative, pigmented,

cystic, superficial multicentric and morphealike. The most common type is the nodular-ulcerative. The lesion is a flesh-colored scaling papule, mostly erythematous to pink, sometimes pigmented, with a surrounding capillary network. It has a pearly border and can show a central ulcer (Fig. 3). This most frequent form may infiltrate the cartilage. Although metastases of BCC are extremely rare, the invasive character of the tumor can cause extensive local tissue destruction. The second most common type is the morphealike or sclerosing subtype. It is more troublesome as it has indistinct margins and infiltrates along deep tissue planes. It spreads centrifugally with a finger-like growth pattern which complicates therapy. The lesion can potentially extend to the temporal bone or parotid gland and remain undetected.

The most successful therapy for basal cell carcinoma is micrographic-controlled surgery (two stage operation). Five-year recurrence rates by micrographic-controlled surgery are reported to be between 1 and 5.6% [21,22]. Nevertheless, BCC found in the middle of the face (so-called H-zone), followed by those on the auricular and preauricular area have the highest rate of recurrence following treatment by excisional surgery, radiation, cryosurgery, curettage or electrodessication - all alternative forms of treatment [23-25]. Several theories attempt to explain the high rate of relapse. The ear has a complex anatomy which can confuse the assessment of tumor boundaries [26]. Further an unusual horizontal growth phase makes this tumor prone to incomplete excision [27]. As mentioned above, the skin on the concave aspect of the outer ear is very thin and close to the perichondrium. This encourages subclinical spread [23] as skin cancers grow both radially and vertically. Additionally numerous embryonic fusion planes in the auricular skin have been suggested that may

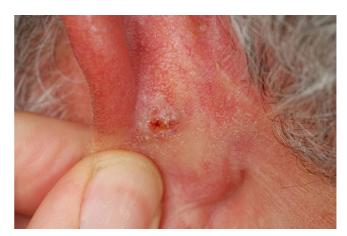

Figure 3
Basalioma. Erythematous papule with indicated pearly border. Remark the central ulceration of the retroauricular located lesion.

contribute to the spread of the tumor [24]. Pensak has described cartilaginous fissures (Santorini) in the lateral floor of the ear canal and a bony dehiscence (*Huschke's* Foramen) in the medial floor of the ear canal to provide pathways for intracranial tumor spread which also have to be considered [28]. In cases of growth into the parotid gland, a lateral parotidectomy with monitoring of the facial nerve has to be performed. Closure of skin defects can be achieved by local flaps in most patients.

Bowens disease (Syn.: Morbus Bowen, carcinoma in situ, squamous intraepidermoid neoplasia)

Bowens disease is an intraepidermal carcinoma in situ, presenting the preinvasive form of squamous cell carcinoma. It is strongly associated with sun exposure and lesions are in up to 83% infected with human papillomavirus (HPV) type 16 [29]. The lesions are erythematous, scaly patches or plaques with irregular borders which can occur anywhere on the skin. They can become hyperkeratotic, crusted, fissured, or ulcerated and generally occur in sun-exposed areas. On the ear, they are most frequently found on the helical rim or the external side of the auricle. Although the size is variable, Nordin et al. describe a mean size on the ear of 18 mm (range 5-70 mm) [30]. Bowens disease is a carcinoma in situ of the epidermis and therefore potentially malignant. Progression to invasive SCC is noted in approximately 10% of Bowen's lesions. It should therefore be completely excised when possible by means of micrographic guided surgery.

Histological the atypical and disordered keratinocytes in bowens disease extend down the follicular epithelium. Superficial, topical treatment is therefore associated with an increased probability of recurrence.

Topical imiquimod, 5-FU, cryotherapy, photodynamic therapy, x-ray and grenz-ray radiation, cauterization or diathermy coagulation therapy are described to be effective but lack mircrographic control [31-33]. The latter forms of treatment can be considered for large lesions which are sometimes spread over the whole ear or for patients who refuse surgery.

# Squamous cell carcinoma

**Squamous cell carcinoma (SCC)** can arise anywhere on the outer ear and potentially involves the middle ear and the lateral skull base. Nevertheless the tumor mostly originates on the helix and anthelix margin where the skin receives the greatest actinic exposure. Patients are in their 5<sup>th</sup> to 6<sup>th</sup> decade of life whereas lesions originating primarily from the external auditory canal generally present 10–15 years earlier. From all patients with SCC of the head and neck, 24% involve the ear and the temporal bone. Sun exposure, fair complexion, cold injury, radiation exposure and chronic infection as well as an association

with HPV induced viral carcinogenesis are among the predisposing factors [20,34,35]. The tumor is a scaly, indurated, irregular maculopapular lesion which shows an exo- or endophytic growth pattern with a hyperkeratotic or ulcerating surface, sometimes accompanied by seroanguinous exudates (Fig. 4). When originating from the external auditory canal hemorrhagic otorrhea, falsely treated as otitis externa, is common. Suspicion should arise and biopsy is mandatory whenever otitis externa fails to respond to adequate conservative therapy.

SCC lesions on the nose and ear have the highest rates of recurrence which might be due to an association with embryonic fusion planes [36]. Therapy should therefore be aggressive as tendency of recurrence is high [37]. A complete excision by means of micrographic surgery with tumor free margins is necessary for a successful outcome

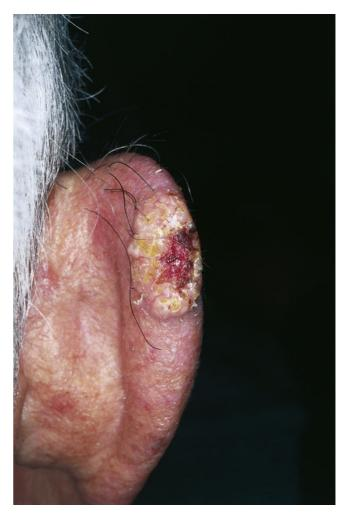

Figure 4
Squamous cell carcinoma. Exophytic, hyperkeratotic tumor with central ulceration, accompanied with seroanguinous exudate.

and should be attempted whenever possible. Although this tumor tends to grow in a vertical fashion it is less likely to respect the barriers of cartilage and bone than BCC. Consequently intratemporal spread with involvement of the external auditory canal is possible and can lead to conductive hearing loss. With further deep extension facial nerve palsy due to destruction of the facial nerve along its vertical or tympanic segment may evolve, and finally a further advancement into the internal auditory canal and cerebellopontine angle may cause dizziness and/or sensorineural hearing loss.

Additionally it is important to investigate for possible regional lymph node metastases which portends poor prognosis. Locoregional metastases follow the lymphatic drainage patterns which include the parotid and upper cervical nodes [38,39]. Nodal involvement is reported to be present in 1-12.5% of all cases [40-42]. Therapy for locoregional metastases is regional lymphadenectomy (Neck-dissection level I-V), followed by postoperative irradiation. It has been suggested that with evidence of lymphovascular or perineural spread in the primary specimen the nearest "sentinel node" should be examined. In cases of histologically aggressive malignancy prophylactic lymphadenectomy and/or regional irradiation should be considered [43,44]. However large multi-institutional studies are missing, therefore the role of sentinel lymph node biopsy for SCC of the head and face region can not be determined so far.

# Non-epithelial tumors of the external ear Non-malignant tumors

Keloid

Keloid is first described in the Smith Papyrus from ancient Egypt [45]. It is derived from the word cheloide which was in the modern languages first mentioned by the French physician Noël Retz in 1790 and later described by Jean Louis Alibert in 1816 [46,47]. It is composed of the Greek words chele  $(x\eta\lambda\eta)$ , meaning crab's claw, and the suffix -oid, meaning like. Keloids are dermal fibrotic lesions which are considered an aberration of the wound healing process. They are included in the spectrum of fibroproliferative disorders and commonly affect the ears. Clinically dense dermal scar tissue projects above the surrounding skin which is sometimes tender or pruritic (Fig. 5). Keloids on the ear can sometimes be pedunculated. Histology shows thick hyalinized collagen bundles, abundant ground substance, few fibroblasts, and few if any foreign body reactions. They are common after small skin excisions, ear piercing, drainage of auricular hematomas, repair of other auricular traumas, viral infection (smallpox, and herpes varicella-zoster) or as secondary keloid formation after prior keloid excision. In a review of 1200 pierced ears, Simplot et al. report a keloid formation in 2.5% [48]. Several procedures have been described for

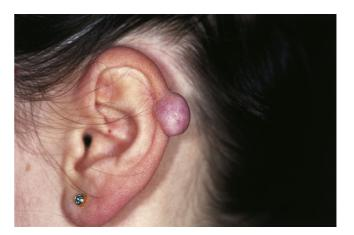

Figure 5
Keloid. Flesh colored to reddish to slight purple nodule on the helical rim. The exophytic tumor shows a smooth surface.

effective treatment of post-surgical keloid scars. They include silicon occlusive dressings, mechanical compression, radiation, cryosurgery, topical Imiquimod application, bleomycin tattooing, intralesional injections of steroids, 5-floururacil, as well as interferon-alpha, -beta or -gamma in combination with excisional surgery [49-55]. Although optimal conditions for the prevention of keloid formation are still unknown the combination of excisional surgery and the placement of a silicone gel sheet over the wound surface with the application of light pressure are known to be advantageous [56-58].

## Pre-neoplasia

Lentigo maligna (Syn.: Hutchinson's freckle)

Lentigo maligna (LM) is a slow-growing, non-invasive melanoma in situ. Little attention is paid to this insidious lesion which can potentially become an invasive lentigo maligna melanoma with a conversion rate of 33-50% [59]. The estimated lifetime risk of LM progressing to LM melanoma is 5% [60]. The lesion begins as an unevenly pigmented and irregularly bordered, brown to black macule which slowly extends in the course of time. The lesions size can sometimes obtain several centimetres. It begins as a tan macule which extends peripherally within the course of several years. Non-surgical therapy such as cryosurgery, radiotherapy, electrodessication and curettage, laser surgery, and topical medications with a recurrence rate ranging from 20 to 100% at 5 years have been described in the literature. Recurrence following standard therapies is common because histologic evaluation can be difficult due to the widespread atypical melanocytes that are present in the background of long-standing sun damage [59]. Whenever excision by means of micrographic-controlled or MOHS surgery is possible it should be the preferred method of treatment as it shows the lowest

recurrence rate (4-5%) and the best form of margin control among all described forms of therapy. As this lesion occurs more frequently in an elderly patient population, alternative forms of treatment, such as radiotherapy, have to be considered when patients present with very large lesions that are not subject to reconstructive surgery.

#### Malignant tumours

## Melanoma (Syn.: malignant melanoma)

Approximately twenty percent of all primary melanomas are located at the head and neck, of which 7–14% are located at the ear's helix and antihelix. Peripheral parts of the ear are more frequently affected. Interestingly the left ear is more often affected than the right ear. The most accepted theory for this phenomenon is the asymetric UV-dosage in anglo-saxon countries with left-hand driven cars. Further, a male predisposition of 61.5–90.5% is reported in the literature with a predisposition for fair-skinned individuals [61-66]. It can be explained with different hair styles which correlate with UV exposition. With the exception of young children this disease affects all age groups. The average age is 50 years.

The patients report an asymmetric flat hyperpigmentation or a raised nodular lesion which has changed in color and size. Amelanotic (non-pigmented) variants exist as well. The three most described subtypes are the superficial spreading melanoma, the nodular melanoma and the lentigno maligna melanoma. Each type has its characteristic growth pattern with a horizontal and a vertical growth phase. All over the body, the superficial spreading melanoma is the most common type (Fig. 6). It shows an intermediate radial growth phase before starting to invade the dermis.

A prolonged radial growth phase is characteristic for Lentigo maligna melanoma. A study by Koh et al showed that 8.3% of all head and neck lentigo maligna melanomas occur on the ear [67]. It begins as a macular lesion with a variable pigmentation with an uneven irregular border which shows a sudden increase in size, induration and darkening of the lesion (Fig. 7). The most aggressive melanoma type is the nodular variant, which is a rapidly growing dark pigmented nodule which invades the dermis early in the disease course. The thin layer of subcutaneous tissue contributes to the distinctive invasiveness and therefore bad prognosis for melanoma on the ear. Key pathologic prognostic features of auricular melanomas include the histological subtype, tumor thickness, level of invasion and presence of ulceration. Jahn et al. showed that age, locality, tumour thickness, histological type, level of invasion and excision margins to be significant risk factors for local recurrence [68]. Nevertheless the overall survival of patients with melanoma on the ear depended only on the tumour thickness and Clark level of

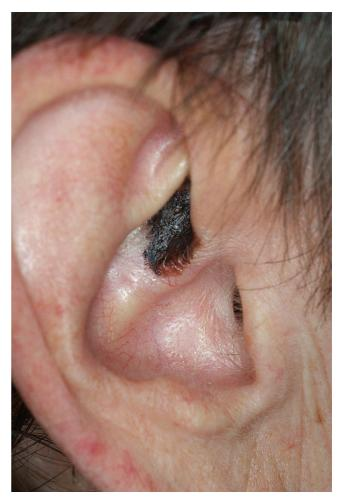

Figure 6
Superficial spreading melanoma. Dark and flat macule with variegated colors. Its borders are irregular, with indentations and notches.

invasion. Therapy is a surgical approach and in some instances adjuvant therapy. Recommended excision margins are 10–20 mm for primary nodular melanoma (NM) or superficial spreading melanoma (SSM) and 5 mm with complete threedimensional histology of excision margins (3D histology) for lentigo maligna melanoma (LMM). The World Health Association requires a safety margin of 5 mm for melanoma *in situ* and 20 mm for melanoma which are >2.1 mm in vertical thickness. Recent studies have shown that margins > 10 mm have the lowest risk of recurrence [68]. In recent years the more aggressive surgical approach has changed towards narrower excision margins as it has been shown to have only an effect on the incidence of local recurrence and only little impact on disease specific survival.

The available data for sentinel node sampling do not permit definitive conclusions regarding a prognostic or even

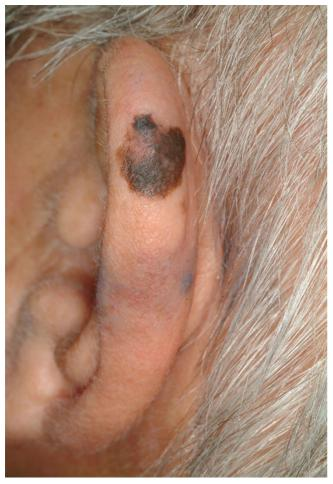

Figure 7 Lentigo maligna melanoma. Irregular pigmented and bordered, brown to black macule with visible bright to reddish regression zone.

therapeutic impact of sentinel lymph node biopsy (SLNB) in patients with melanoma of the ear. Patients with tumours thicker than 1 mm are currently undergoing SLNB and should be included in large multicenter studies. In special cases where surgical removal of a lentigo maligna melanoma is not possible, radiation therapy should be considered as an alternative with good results [69]. Unfortunately this tumor is aggressive, with a tendency for spreading to both regional lymph nodes and distant sites. One third of all patients presenting with auricular melanoma have cervical lymph node involvement. As the correlation between melanoma location and drainage is inconsistent lymphoscintigraphy with sentinel node sampling seems to be the primary method of identifying nodal disease [70,71]. However a final evaluation is not possible. Adjuvant therapy includes chemotherapy, immunotherapy, and radiation.

Inflammatory lesions

Winkler Disease (Syn.: Chondrodermatitis Nodularis Chronica Helicis)

Winkler Disease is a chronic perichondritis which is thought to be related to limited vascularity at the lateral and anterior aspect of the auricle. The skin is tightly stretched over the underlying cartilage with minimal subcutaneous tissue which results in limited vascularity and ischaemia which is thought to promote the development of this lesion [72]. Mostly located on the helix this disease is characterized by a hard nodule which involves the skin and the cartilage of the ear (Fig. 8). Patients present with severe pain in the affected ear especially when slept on it at night. Although conservative treatment (radiation, topical antibiotics, intralesional steroids) has been described

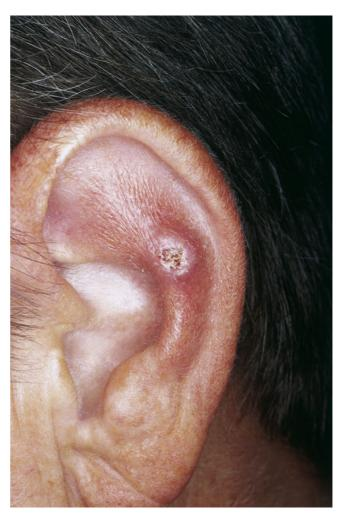

Figure 8
Winkler disease. Ulcerated nodule with overlying crust. The surrounding skin is inflamed as indicated by the red color. Remark: If painful ulcerated nodules are present at the external ear, Winkler disease has to be kept in mind.

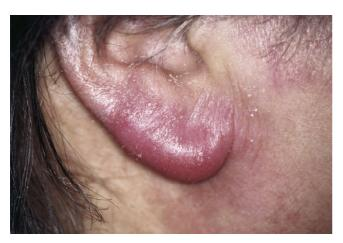

Figure 9 Lymphocytoma. Visible intensely red-violet swelling of the right earlobe.

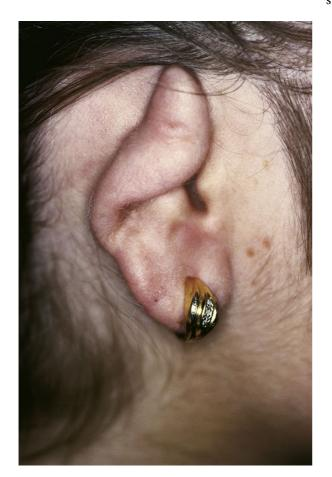

Figure 10 Polychondritis recidivans. Visible deformity of the ears cartilage, resulting from recurrent chondritis.

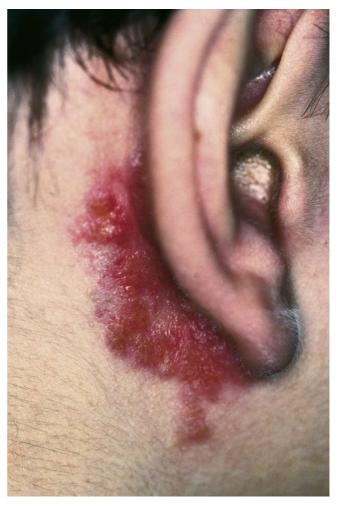

Figure 11 Cutaneous tuberculosis. Retroauricular located red, partially brownish plaque with smooth surface.

urgical excision should be preferred as lesions show a tendency to recur. A minimal skin excision should be combined with a more extensive cartilage resection to avoid recurrence [73].

Lymphocytoma (Syn.: Lymphadenosis cutis benigna)

Lymphocytoma can be an early manifestation of an infection with *Borellia burgdorferi* causing Lyme disease. Initially it causes a characteristic rash, erythema chronicum migrans, which is located at the tic bite area. During the second stage an intensely red-violet swelling of the earlobe is characteristic (Fig. 9). An infection with Borellia burgdorferi is the case in one third of all earlobe lymphocytomas wherefore is has to be ruled out serologically when suspected. The majority (two third of all cases) are idiopathic. Antibiotic therapy consists of doxycyclin p.o. for 2–3 weeks. When the lesions do not improve under

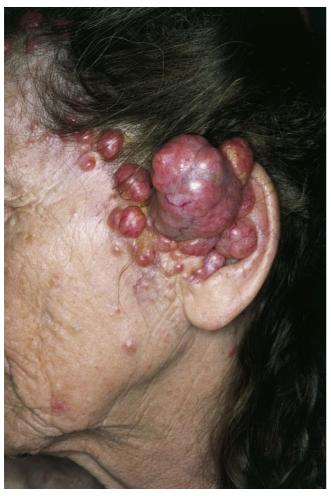

Figure 12
Cylindroma. Numerous pink, red, and partially bluish, firm nodules, affecting the upper parts of the ear and spreading to the left cheek. The distribution and arrangement of tumor masses resemble a bunch of grapes.

antibiotic treatment pseudolymphoma is one possible differential diagnosis. Small lesions can be excised.

# Infectious lesions

Infectious lesions of the external ear are rarely subject to surgical intervention. Nevertheless drainage of the subperichondral space and surgical removal of necrotic ear tissue following infectious diseases of the external ear are sometimes necessary.

Auricular chondritis and perichondritis is an infection of the auricle. Clinically the ear appears erythematous, tender and a fluctuant swelling is mostly present. Typically an inciting event (piercing, surgery, trauma, wrestling, acupuncture) is followed by an infection resulting from the collection of blood or serum in the subperichon-

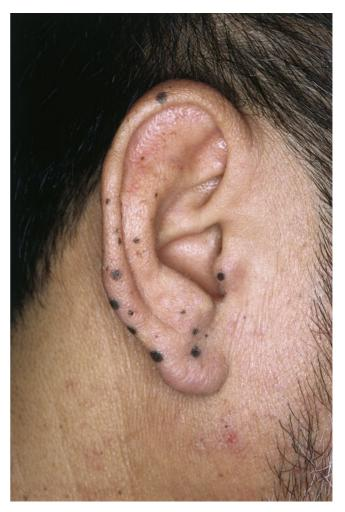

Figure 13
Multiple blue naevus: Multiple, gray to blue, pinheadsized macules affecting the external ear. If multiple
blue naevi appear at the head and neck, remind that
rare syndromes (e.g. Carney's syndrome) may be
causal.

drial space [74]. The most common organisms which have been tested as causative are *S. aureus*, *P. aeruginosa* and *Proteus* species [75]. The subperichondral space must be surgically evacuated and antibiotic therapy consisting of an antipseudomonal aminopenicillin or a flourquinolone for a period of 2–4 weeks, applied [76]. As a result of recurring chondritis persisting deformities of the ears' cartilage can remain (Fig. 10).

Lupus vulgaris is a persistent form of cutaneous tuberculosis which potentially involves the ear. Lesions are sharply defined and brown, with a gelatinous consistency on erythematous base (Fig. 11). Therapy is a combination of antibiotics (isoniazid, rifampicin, pyrazinamide and ethambutol) given over a period of several months, and

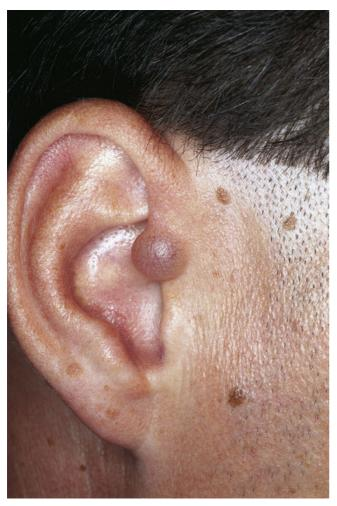

Figure 14
Auricular appandage: Dome-shaped, flesh-colored nodule with smooth surface at the upper part of the tragus.

surgical excision of necrotic tissue. As tuberculosis is enjoying a renaissance in western countries the incidence of cutaneous tuberculosis will increase in the future.

#### Rare Lesions

Cylindroma (Syn.: Cylindroma, Spiegler's Tumor, Turban Tumor) Cylindroma is benign, solitary or group-like skin colored or light red, bulging, protuberand tumors with a flat, shining surface. They are usually located at the head and neck (turban tumor) and can potentially involve the ear (Fig. 12). They most likely represent very primitive sweat gland tumors originating from eccrine or apocrine glands. Histologically they show apocrine, eccrine, secretory, and ductal features, and the exact cellular origin of cylindromas remains unknown. Although benign, malignant transformation (cylindrocarcinoma) has been reported,

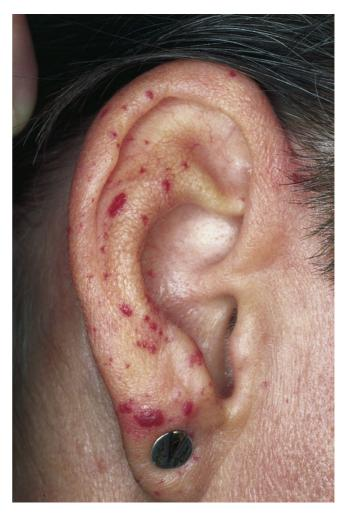

Figure 15
Osler-Weber-Rendu Disease. Multiple, punctuate, red macules and papules corresponding to hemangiomas and telangiectases.

in which case surgical excision is the treatment of choice [77].

### Adnexal Tumours (Syn.: Sweat gland tumours)

As the skin of the external auditory canal shows a high concentration of ceruminal glands it is susceptible for this already very rare type of benign and malignant tumours. Benign adnexal tumours include ceruminous adenomas and pleomorphic adenoma which are best treated by wide local excision [78]. Malignant adnexal tumours include adenoidcystic-, mucinous-, cylindro-, poro-, spiradeno and adenocarcinoma [79-81]. They should be treated by an initial aggressive wide en bloc surgical resection with a primary lateral or subtotal temporal bone resection stage dependent combined with a parotidectomy and neck dissection. Even in T1 tumours local resection is described to be not sufficient [82]. However due to their rarity, a fur-

ther discussion of these individual tumors is beyond the scope of this article.

Blue Nevus (Syn.: Naevus bleu, Tieche's Nevus)

The **blue nevus** is a variant of a common benign mole which can be clinically misdiagnosed as a melanoma. The lesion is a gray blue to dark blue, smooth surfaced macule which is composed of melanocytes. When multiple blue nevi are located at the head and neck Carney's syndrome, a rare association of blue nevi with hypercortisolism and a variety of nonendocrine (myxomas) and endocrine tumors should be considered (Fig. 13). Solitary, stable lesions can be observed. A changing pigmented lesion should be biopsied to rule out the differential diagnosis of a malignant melanoma.

Auricular appendages are themselves harmless lesions (Fig. 14). In very rare cases they can be cutaneous manifestation of a complex disease. Goldenhar syndrome, Wildervanck syndrome, and VACTERL association are very rare diseases which should be considered further. Surgical therapy is only done according to a specific wish of the patient.

Osler-Weber-Rendu Disease (Hereditary hemorrhagic teleangiectasia) is an autosomal dominant disease which manifests itself with multiple punctuate hemangiomas and telangiectases (Fig. 15). Additional characteristics are epistaxis and mucocutaneous visceral arteriovenous malformations. Laser therapy with a long-pulsed Nd:YAG laser, flash-pumped dye laser, or an intense pulsed light (IPL) system has been described as effective.

## Conclusion

The outer ear with the auricle and ear canal can be affected by a variety of different skin lesions and dermatologic conditions. They can be either solitary lesions which are locally limited to the ear or are part of a generalized dermatologic condition. They can afflict skin, cartilage, glands, vessels and hair follicles of the outer ear.

The outer ear itself plays a functional role in audition by collecting and transmitting sound. Additionally it has an important effect on facial appearance and therefore on the individual psychological disposition. Although the auricles skin macroscopically shares the anatomy and physiology of the bodys skin it shows some histological differences compared to the rest of the bodys skin. This specific anatomical peculiarities should be considered when treating skin lesions on the ear.

In cloncusion, the authors suggest that an interdisciplinary approach that combines surgery, dermatology and otolaryngology can provide optimal care for the patient. The most common skin diseases of the outer ear which are

potentially subject of surgical or laser therapy have been described briefly in this review.

# **Competing interests**

The author(s) declare that they have no competing interests.

#### **Authors' contributions**

MS: Documented and prepared the draft. DS: Edited the manuscript, revision of bibliography and helped in preparing the draft. DB: Revised and edited the manuscript. PA: Literature search, and helped with editing of the manuscript. BM: Revised the manuscript, literature search. FGB: Helped in preparing the draft and edited most of the manuscript. All authors read and approved the final manuscript.

## **Acknowledgements**

The written consent was obtained from the patients.

#### References

- Konishi E, Nakashima Y, Manabe T, Mazaki T, Wada Y: Irritated seborrheic keratosis of the external ear canal. Pathol Int 2003, 53:622-6
- Rigopoulos D, Rallis E, Toumbis-loannou E: Seborrhoeic keratosis or occult malignant neoplasm of the skin? Eur Acad Derm Venereol 2002. 16:168-170.
- Murphy GF, Elder DE: Seborrheic keratosis. In Atlas of Tumor Pathology. Non-Melanocytic Tumors of the Skin, 3rd series Edited by: Rosai J. Washington DC: AFIP; 1991:13-19.
- Mehrabi D, Leonhardt JM, Brodell RT: Removal of keratinous and pilar cysts with the punch incision technique: analysis of surgical outcomes. Dermatol Surg 2002, 28:673-7.
- gical outcomes. Dermatol Surg 2002, 28:673-7.

  5. Dorn M, Plewig G: Acanthoma fissuratum cutis. Hautarzt 1981, 32:145-8.
- Benedetto AV, Bergfeld WF: Acanthoma fissuratum. Histopathology and review of the literature. Cutis 1979, 24:225-9.
- Rist TE, Marks JG: Granuloma fissuratum masquerading as a skin tumor. Cutis 1980, 25:663.
- Lever WF, Schaumburg-Lever G: Histopathology of the skin Philadelphia: J.B. Lippincott; 1983:42-46.
- Emmett AJ, Broadbent GD: Shave excision of superficial solar skin lesions. Plast Reconstr Surg 1987, 80:47-54.
- Smith SR, Morhenn VB, Piacquadio DJ: Bilateral comparison of the efficacy and tolerability of 3% diclofenac sodium gel and 5% 5-fluorouracil cream in the treatment of actinic keratoses of the face and scalp. J Drugs Dermatol 2006, 5:156-9.
- 11. Smit JV, de Sevaux RG, Blokx WA, van de Kerkhof PC, Hoitsma AJ, de Jong EM: Acitretin treatment in (pre)malignant skin disorders of renal transplant recipients: Histologic and immunohistochemical effects. J Am Acad Dermatol 2004, 50:189-196.
- Alexiades-Armenakas MR, Geronemus RG: Laser-mediated photodynamic therapy of actinic keratoses. Arch Dermatol 2003, 139:1313-20.
- Newman MD, Weinberg JM: Topical therapy in the treatment of actinic keratosis and basal cell carcinoma. Cutis 2007, 79:18-28.
- Bart RS, Andrade R, Kopf AW: Cutaneous horns. A clinical and histopathologic study. Acta Derm Venereol 1968, 48:507-15.
- Baruchin A, Sagi A, Lupo L, Hauben DJ: Cutaneous horn (Cornu cutaneum). Int J Tissue React 1984, 6:355-7.
- Mehregan ÁH: Cutaneous horn: a clinicopathological study. Dermatol Dig 1965, 4:45-54.
- Yu RC, Pryce DW, Macfarlane AW, Stewart TW: A histopathological study of 643 cutaneous horns. Br J Dermatol 1991, 120:449 52
- MacKie RM: Epidermal skin tumours. In Rook and Wilkinson and Ebling's Textbook of Dermatology sixth edition. Edited by: Champion

- RH, Burton JL, Burns DA, Breathnach SM. Oxford: Blackwell Science; 1998:1673-4.
- Kastanioudakis I, Skevas A, Assimakopoulos D, Daneilidis B: Cutaneous horn of the auricle. Otolaryngol Head Neck Surg 1998:735.
- Hyams VJ, Batsakis JG, Michaels L: Tumors of the upper respiratory tract and ear. In Atlas of tumour pathology Volume 25. Edited by: Hartmann WH, Sobin LH. Washington, DC: Armed Forces Institute of Pathology; 1988:343.
- Rowe DE, Carroll RJ, Day CL: Long-term recurrence rates in previously untreated basal cell carcinoma: implications for patient follow-up. J Dermatol Surg Oncol 1989, 15:315-328.
   Rowe DE, Raymond JC, Day CL: Mohs' surgery is the treatment
- Rowe DE, Raymond JC, Day CL: Mohs' surgery is the treatment of choice for recurrent basal cell carcinoma. J Dermatol Surg Oncol 1989, 15:424-431.
- Levine HL, Bailin PL: Basal cell carcinoma of the head and neck: identification of the high risk patient. Laryngoscope 1980, 90:955-61.
- Bailin PL, Levine HL, Wood BG, Tucker HM: Cutaneous carcinoma of the auricular and periauricular region. Arch Otolaryngol 1980, 106:692-696.
- Caloglu M, Yurut-Caloglu V, Kocak Z, Uzal C: Metastatic giant basal cell carcinoma and radiotherapy. J Plast Reconstr Aesthet Surg 2006, 59:783-4.
- Niparko JK, Swanson NA, Baker SR, Telian SA, Sullivan MJ, Kemink JL: Local control of auricular, periauricular, and external canal cutaneous malignancies with Mohs surgery. Laryngoscope 1990, 100:1047-51.
- Robbins P, Nix M: Analysis of persistant disease on the Ear following Mohs' surgery. Head Neck Surg 1984, 6:998-1006.
- Pensak ML: Skull Base surgery. In Surgery of the ear 4th edition. Edited by: Glasscock ME, Shambaugh GE. Philadelphia: WB Saunders; 1990:530-33
- Clavel CE, Huu VP, Durlach AP, Birembaut PL, Bernard PM, Derancourt CG: Mucosal oncogenic human papillomaviruses and extragenital Bowen disease. Cancer 1999, 86:282-7.
- Nordin P: Curettage-cryosurgery for non-melanoma skin cancer of the external ear: excellent 5-year results. Br J Dermatol 1999, 140:291-3.
- 31. Heising RA: Treatment of Bowen's disease of the ear by the combined use of cryosurgery and topical 5-fluorouracil. *Cutis* 1979, 24:271-5.
- 32. Rosen T, Harting M, Gibson M: **Treatment of Bowen's disease** with topical **5% imiquimod cream: retrospective study.** Dermatol Surg 2007, **33:**427-31.
- 33. Cox NH, Eedy DJ, Morton CA: Guidelines for management of Bowen's disease: 2006 update. Br J Dermatol 2007, 156:11-21.
- Nindl I, Gottschling M, Stockfleth E: Human papillomaviruses and non-melanoma skin cancer: Basic virology and clinical manifestations. Dis Markers 2007, 23:247-59.
- 35. Molho-Pessach V, Lotem M: Viral carcinogenesis in skin cancer. Curr Probl Dermatol 2007, 35:39-51.
- Panje WR, Ceilley RI: The influence of embryology of the midface on the spread of epithelial malignancies. Laryngoscope 1979, 89:1914-20.
- 37. Yoon M, Chougule P, Dufresne R, Wanebo HJ: Localized carcinoma of the external ear is an unrecognized aggressive disease with a high propensity for local regional recurrence. Am J Surg 1992, 164:574-7.
- Khurana VG, Mentis DH, O'Brien CJ, Hurst TL, Stevens GN, Packham NA: Parotid and neck metastases from cutaneous squamous cell carcinoma of the head and neck. Am J Surg 1995, 170:446-50.
- Brown RO, Osguthorpe JD: Management of the neck in non-melanocytic cutaneous carcinomas. Otolaryngol Clin North Am 1998, 31:841-56.
- Kraus DH, Carew JF, Harrison LB: Regional lymph node metastasis from cutaneous squamous cell carcinoma. Arch Otolaryngol Head Neck Surg 1998, 124:582-7.
- Dinehart SM, Pollack SV: Metastases from squamous cell carcinoma of the skin and lip. J Am Acad Dermatol 1989, 21:241-7.
   Cherpelis BS, Marcusen C, Lang PG: Prognostic factors for
- Cherpelis BS, Marcusen C, Lang PG: Prognostic factors for metastasis in squamous cell carcinoma of the skin. Dermatol Surg 2002, 28:268-73.
- 43. Rowe DE, Carroll RJ, Day CL: Prognostic factors for local recurrence, metastasis, and survival rates in squamous cell carci-

- noma of the skin, ear, and lip. J Am Acad Dermatol 1992, 26:976-90.
- Osguthorpe JD, Abel CG, Lang P, Hochman M: Neurotropic cutaneous tumors of the head and neck. Arch Otolaryngol Head Neck Surg 1997, 123:871-6.
- Wilkins RH: Neurosurgical Classic. XVII.: Edwin Smith Surgical Papyrus. J Neurosurg 1964, 21:240-4.
- Retz N: Traite des Maladies de la Peau et de celles de l'Esprit 3rd edition. Mequignon, Paris; 1790:155.
- Alibert JL: Note sur la chéloïde. Journal universel des sciences médicales 1816, 2:207-216.
- Simplot TC, Hoffman HT: Comparison between cartilage and soft tissue ear piercing complications. Am J Otolaryngol 1998, 19:305-10.
- Sand M, Sand D, Boorboor P, Mann B, Altmeyer P, Hoffmann K, Bechara FG: Combination of surgical excision and custom designed silicon pressure splint therapy for keloids on the helical rim. Head Face Med 2007, 12;3(1):14.
- 50. Kauh YC, Rouda S, Mondragon G, Tokarek R, diLeonardo M, Tuan RS, Tan EM: Major suppression of pro-alpha I (I) type I collagen gene expression in the dermis after keloid excision and immediate intrawound injection of triamcinolone acetonide. 

  | Am Acad Dermatol 1997, 37:586-9.
- Ogawa R, Mitsuhashi K, Hyakusoku H, Miyashita T: Postoperative electron-beam irradiation therapy for keloids and hypertrophic scars: retrospective study of 147 cases followed for more than 18 months. Plast Reconstr Surg 2003, 111:547-53.
- Naeini FF, Najafian J, Ahmadpour K: Bleomycin tattooing as a promising therapeutic modality in large keloids and hypertrophic scars. Dermatol Surg 2006, 32:1023-9.
- Maarouf M, Schleicher U, Schmachtenberg A, Ammon J: Radiotherapy in the management of keloids. Clinical experience with electron beam irradiation and comparison with X-ray therapy. Strahlenther Onkol 2002, 178:330-5.
- Rusciani L, Rossi G, Bono R: Use of cryotherapy in the treatment of keloids. J Dermatol Surg Oncol 1993, 19:529-34.
- Berman B, Kaufman J: Pilot study of the effect of postoperative imiquimod 5% cream on the recurrence rate of excised keloids. J Am Acad Dermatol 2002, 47:209-11.
- Ahn ST, Monafo WW, Mustoe TA: Topical silicone gel: A new treatment for hypertrophic scars. Surgery 1989, 106:781-6.
- Sproat JE, Dalcin A, Weitauer N, Roberts RS: Hypertrophic sternal scars: Silicone gel sheet versus Kenalog injection treatment. Plast Reconstr Surg 1992, 90:988-92.
- Fulton JE: Silicone gel sheeting for the prevention and management of evolving hypertrophic and keloid scars. Dermatol Surg 1995, 21:947-51.
- Weinstock MA, Sober AJ: The risk of progression of lentigo maligna to lentigo maligna melanoma. Br J Dermatol 1987, 116:303-10.
- McKenna JK, Florell SR, Goldman GD, Bowen GM: Lentigo maligna/lentigo maligna melanoma: current state of diagnosis and treatment. Dermatol Surg 2006, 32:493-504.
- 61. Byers RM, Smith JL, Russell N, Rosenberg V: Malignant melanoma of the external ear. Review of 102 cases. Am J Surg 1980, 140:518-21.
- Davidsson A, Hellquist HB, Villman K, Westman G: Malignant melanoma of the ear. J Laryngol Otol 1993, 107:798-802.
- 63. Arons MS, Savin RC: Auricular cancer. Some surgical and pathologic considerations. Am J Surg 1971, 122:770-6.
   64. Pockaj BA, Jaroszewski DE, Dicaudo DJ, et al.: Changing surgical
- 64. Pockaj BA, Jaroszewski DE, Dicaudo DJ, et al.: Changing surgical therapy for melanoma of the external ear. Ann Surg Oncol 2003, 10:689-96.
- Narayan D, Ariyan S: Surgical considerations in the management of malignant melanoma of the ear. Plast Reconstr Surg 2001, 107:20-4.
- Dost P, Lehnerdt G, Kling R, Wagner SN: Surgical therapy of malignant melanoma of the external ear. HNO 2004, 52:33-7.
- 67. Koh HK, Michalik E, Sober AJ, et al.: Lentigo maligna melanoma has no better prognosis than other types of melanoma. J Clin Oncol 1984, 2:994-1001.
- Jahn V, Breuninger H, Garbe C, Moehrle M: Melanoma of the ear: prognostic factors and surgical strategies. Br J Dermatol 2006, 154:310-8.
- Stevenson O, Ahmed I: Lentigo maligna: prognosis and treatment options. Am J Clin Dermatol 2005, 6:151-64.

- 70. Cole MD, Jakowatz J, Evans GR: Evaluation of nodal patterns for melanoma of the ear. Plast Reconstr Surg 2003, 112:50-6.
- Wagner JD, Park HM, Coleman JJ 3rd, Love C, Hayes JT: Cervical sentinel lymph node biopsy for melanomas of the head and neck and upper thorax. Arch Otolaryngol Head Neck Surg 2000, 126:313-21.
- 72. Rickli H, Hardmeier T: Winkler's chondrodermatitis nodularis chronica helices. Pathologe 1988, 9:25-9.
- Munnoch DA, Herbert KJ, Morris AM: Chondrodermatitis nodularis chronica helicis et antihelicis. Br J Plast Surg 1996, 49:473-6.
- 74. More DR, Seidel JS, Bryan PA: Ear piercing techniques as a cause of auricular chondritis. Pediatr Emerg Care 1999, 15: 189-192.
  75. Martin R, Yonkers AJ, Yarington CT: Perichondritis of the ear.
- Laryngoscope 1976, 86:664-673.
- 76. Noel SB, Scallan P, Meadors MC, Meek TJ Jr, Pankey GA: Treatment of Pseudomonas aeruginosa auricular perichondritis with oral ciprofloxacin. J Dermatol Surg Oncol 1989, 15:633-7.
- 77. Lotem M, Trattner A, Kahanovich S, Rotem A, Sandbank M: Multiple dermal cylindroma undergoing a malignant transformation. Int | Dermatol 1992, 31:642-644.
- 78. Hicks GW: Tumors arising from the glandular structures of the external auditory canal. Laryngoscope 1983, 93:326-40.
- 79. Meyer TK, Rhee JS, Smith MM, Cruz MJ, Osipov VO, Wackym PA: External auditory canal eccrine spiradenocarcinoma: a case report and review of literature. Head Neck 2003, 25:505-10.
- Klenzner T, Arapakis I, Kayser G, Boedeker CC: Eccrine porocarcinoma of the ear mimicking basaloid squamous cell carcinoma. Otolaryngol Head Neck Surg 2006, 135:158-60.
- 81. Völter C, Baier G, Schwager K, Müller JG, Rose C: Cylindrocarcinoma in a patient with Brooke-Spiegler syndrome. Laryngorhinootologie 2002, 81:243-6.
- 82. Kollert M, Draf W, Minovi A, Hofmann E, Bockmühl U: Carcinoma of the external auditory canal and middle ear: therapeutic strategy and follow up. Laryngorhinootologie 2004, 83:818-23.

Publish with **Bio Med Central** and every scientist can read your work free of charge

"BioMed Central will be the most significant development for disseminating the results of biomedical research in our lifetime."

Sir Paul Nurse, Cancer Research UK

Your research papers will be:

- available free of charge to the entire biomedical community
- peer reviewed and published immediately upon acceptance
- cited in PubMed and archived on PubMed Central
- · yours you keep the copyright

Submit your manuscript here: http://www.biomedcentral.com/info/publishing\_adv.asp

